# Team activation in minutes with RapidAI: PSC to CSC



“91 minutes may be the best door at a PSC to recanalization at a CSC I have ever seen in my career.”

**Daniel Gibson, MD**  
Ascension Health



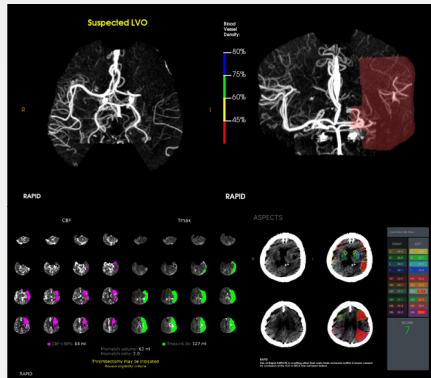

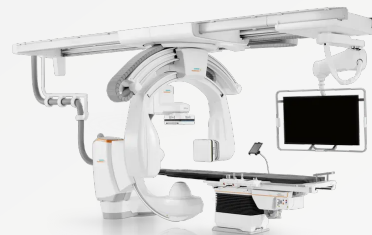

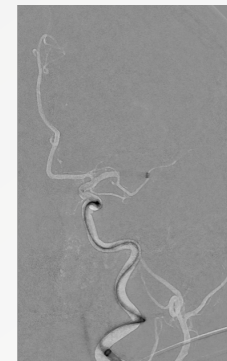

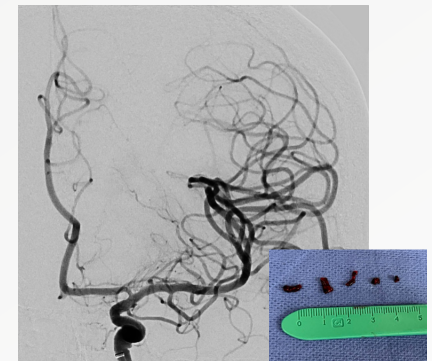

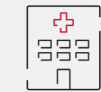

11:53 am

- 75 y/o female with history of atrial fibrillation and Parkinson’s disease arrives at Ascension All Saints Primary Stroke Center

11:53 am – 12:06 pm

- NCCT, CTA, and CTP imaging performed
- Rapid LVO alert and all imaging outputs transmitted to clinical team within 90 seconds of scan completion**

12:46 am

- Departure from All Saints to CSC via helicopter
- Air travel 14 min vs 45 min drive

1:00 pm

- Arrival at CSC Ascension Columbia St. Mary’s Hospital
- Straight to Angio for thrombectomy

1:20 pm

- Arterial puncture
- Fluoroscopy showed left M1 occlusion

1:24 pm

- Single Pass TICI 3
- Only a 4-minute procedure
- Complete recovery of right-sided weakness and significant improvement in speech**